

Figure 1 – Venous Dermatitis / Leg Ulcers



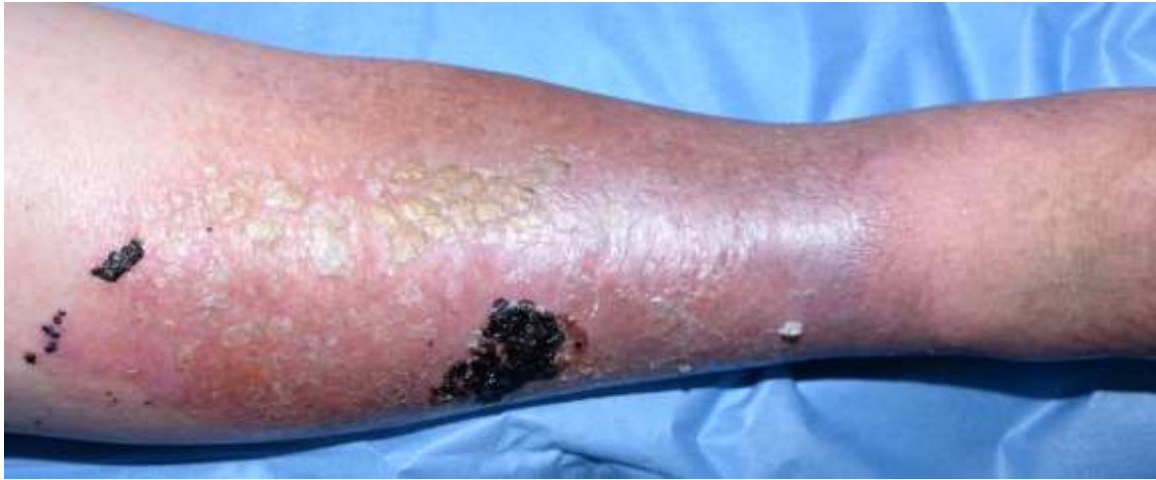

Copyright 2022 by NHSGGC Medical Illustration Services - all rights reserved